

Case Study #7

DISCLAIMER: These pictures are original and are **NOT** to be used anywhere else **WITHOUT my written permission**. Not on any website, publication, etc. This site is now officially copyrighted.

Age:
41 M

Medical History:
No problems, meds
Smoker

Dental History:
It has been "many years" since last dental visit.
Last dental visit was in Europe.
Apprehensive.

Xrays before treatment:

You can click on any pic to see a larger view



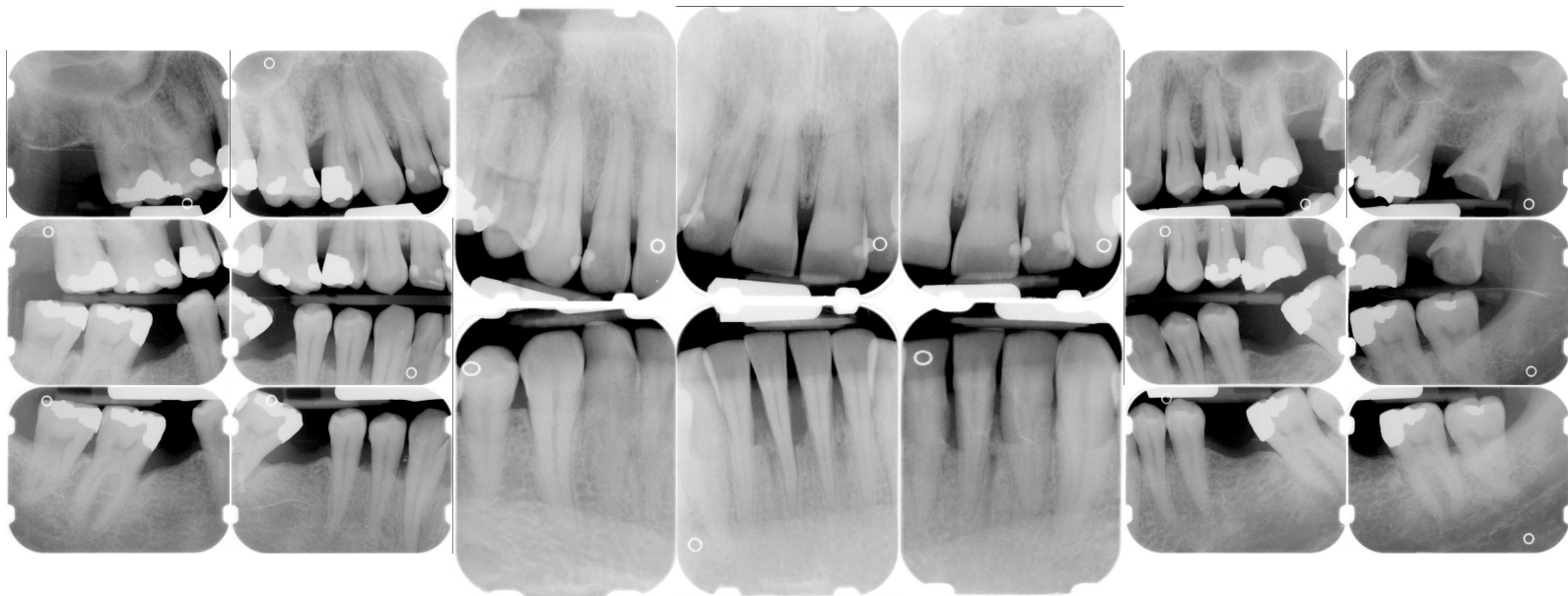

Intraoral pics before tx:

None on this pt, sorry :(

Perio Charting:

Date	1	2	3	4	5	6	7	8	9	10	11	12	13	14	15	16
		4 3 4	4 3 4		6 3 4	4 3 4	4 3 4	4 3 4	4 2 3	3 2 3	3 2 3	3 3 4	4 3 5	5 3 4		5 5 5
		6 5 6	6 5 6		7 4 4	4 4 4	4 4 4	4 4 4	4 4 5	5 4 5	5 4 4	4 4 4	4 5 5	6 5 6		7 6 6
	6 6 6	6 5 6		5 4 5	5 4 5	5 4 4	4 4 4	4 4 4	4 3 4	4 3 4	4 3 4	4 3 4	5 5 4		6 6 6	6 8 8
	6 5 6	6 5 4		5 4 5	5 4 5	5 4 5	5 4 5	5 4 6	6 4 4	4 4 4	4 4 5	5 4 5	5 4 5		5 4 6	6 4 6
	<u>32</u>	<u>31</u>	<u>30</u>	<u>29</u>	<u>28</u>	<u>27</u>	<u>26</u>	<u>25</u>	<u>24</u>	<u>23</u>	<u>22</u>	<u>21</u>	<u>20</u>	<u>19</u>	<u>18</u>	<u>17</u>

Summary Data Comparison

Date	Bleeding		Suppuration		Furcation		Mobility	PD > Alert		CAL < 0		CAL 1-3		CAL 4-5		CAL 6+	
	Teeth	Sites	Teeth	Sites	Teeth	Sites	Teeth	Teeth	Sites	Teeth	Sites	Teeth	Sites	Teeth	Sites	Teeth	Sites
	9	17	0	0	0	0	0	27	140	0	0	10	16	27	110	13	36

Xrays after tx:

Coming soon

Coming soon

Treatment:

- Initial Exam, FMX by dentist
From this point on, just discussing dental hygiene appts.
Perio chart
Gen. inflammation
Mod. stain, heavy supragingival and subgingival calculus.
OHI -- daily flossing, gave pt interdental cleaners to clean between open spaces, showed radiographs and bone loss -- compared to healthy bone pictures. Exp to pt that he has periodontal disease, etiology of disease, etc.
- 2nd visit -- SRP UL, LL (2 quads 04341)
Anesthesia was administered
Heavy calculus, tenacious
Mod plaque
Heavy hemo w/scaling
Rev. homecare
- 3rd visit -- SRP UR, LR (2 quads 04341)
Anesthesia was administered
Heavy calculus, tenacious
Mod plaque
Heavy hemo w/scaling
Rev. homecare
- awaiting pt's reeval appt. -- will keep updated.

What would you have done in this case?

Please leave let me know by emailing me to amyrdh@aol.com.

